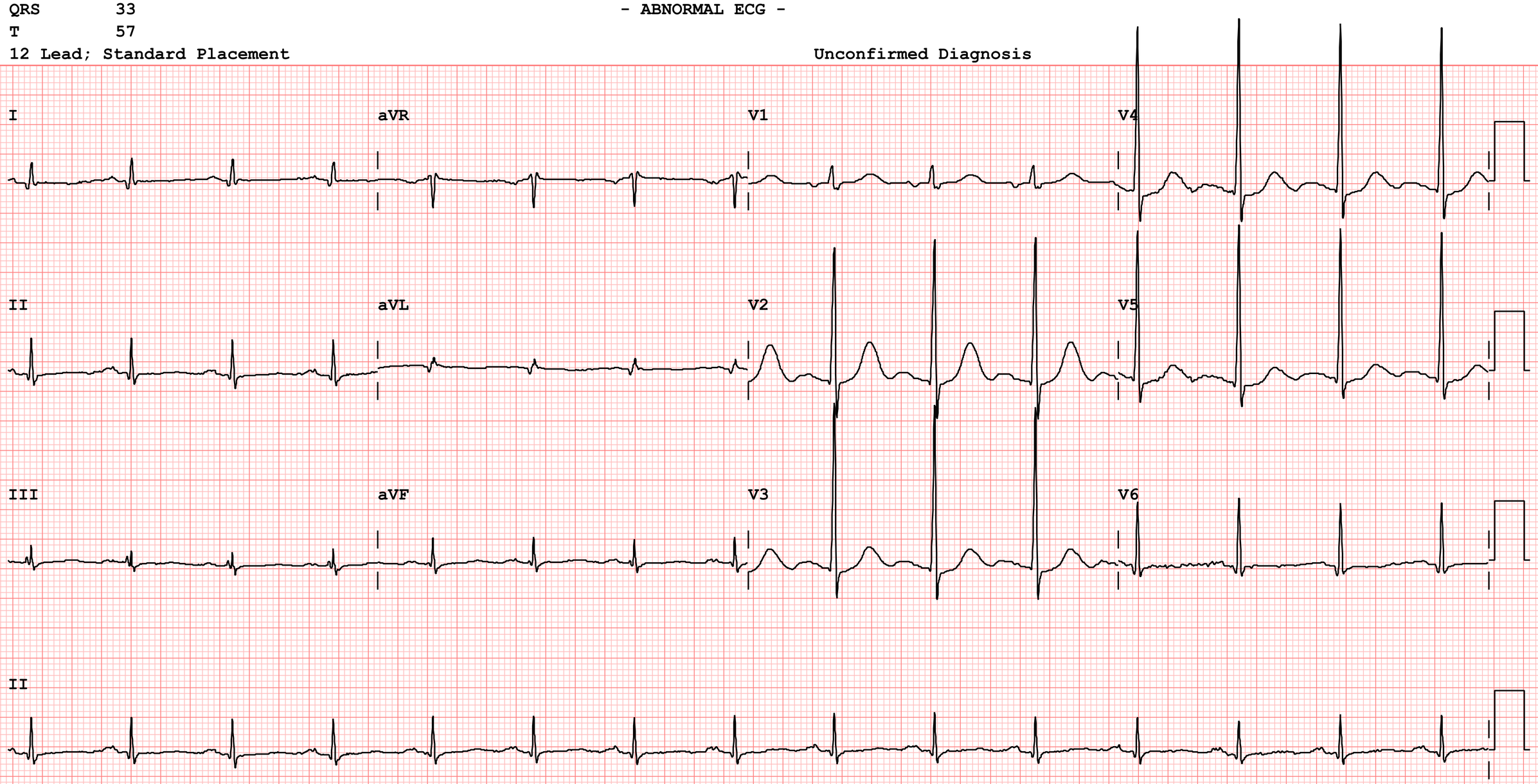
CHALLA MURALIDHARREDDY 09/10/2021 11:20:10

73 Years Male SRINIVASA HEART CENTRE,HNK,WGL.

Rate	88	. SINUS RHYTHM.....normal P axis, V-rate 50- 99
RR	682	. POSTERIOR INFARCT, OLD.....prom R T, V1-V3 or Q >40mS, V7-V9
PR	154	. NONSPECIFIC T ABNORMALITIES, LATERAL LEADS.....T <-0.10mV, I aVL V5 V6
QRSD	92	. PROLONGED QT INTERVAL.....QTc >500mS
QT	422	
QTcB	511	
QTcF	479	
--AXIS--		
P	51	
QRS	33	
T	57	

- ABNORMAL ECG -

12 Lead; Standard Placement Unconfirmed Diagnosis



Device: Speed: 25 mm/sec Limb: 10 mm/mV Chest: 10.0 mm/mV F 60~ 0.15-150 Hz 100B CL P?